

Available online at www.sciencerepository.org

Science Repository



Case Report

Recurrent Ovarian Torsion in a Premenarchal Girl

Yee Lin Lee^{1,2*}, York Tien Lee³, Xinyi Chin¹, Aravind Sreedharan¹ and Rashida Farhad Vasanwala¹

¹Department of Paediatric Endocrinology, KK Women's and Children's Hospital, Singapore

²Department of Paediatrics, Universiti Putra Malaysia, Serdang, Selangor, Malaysia

³Department of Paediatric Surgery, KK Women's and Children's Hospital, Singapore

ARTICLE INFO

Article history:

Received: 8 November, 2019

Accepted: 4 December, 2019

Published: 17 December, 2019

Keywords:

Ovarian torsion

premenarchal girls

laparoscopic detorsion

ABSTRACT

A 10-year-old girl presented with a recurrence of left ovarian torsion where she presented with intermittent left sided abdominal pain for 2 days. She had a similar presentation occurring 1 month ago. The patient underwent successful ovarian salvage with laparoscopic left ovary detorsion and bilateral oophorectomy 5 hours after presentation. Tumour markers were not raised. Intraoperative incisional ovarian biopsy showed no evidence of malignancy. Ovarian torsion is a rare gynaecological emergency in children with non-specific symptoms. Early recognition and surgery are important to prevent ovarian necrosis. The presentation of acute onset unilateral abdominal pain on the background of a similar previous presentation should alert the clinician of this diagnosis. Although ovarian torsions occur more commonly in the presence of adnexal masses more than 5cm in size, it can also occur in normal ovaries especially in the premenarchal age group. Laparoscopic detorsion is the treatment of choice with oophorectomy a feasible option for prevention of a recurrence. Close follow up with ovarian surveillance is required to ensure resolution of ovarian enlargement.

© 2019 Yee Lin Lee. Hosting by Science Repository.

Introduction

Ovarian torsion has an incidence rate of 2/10 000 to 4.9/100 000 [1]. The symptoms are non-specific ranging from abdominal pain, nausea, vomiting or low-grade fever. The difficulty to differentiate this condition from other surgical conditions e.g. appendicitis, gastroenteritis or renal colic often leads to delayed diagnosis. A 15-year retrospective study by Othman et al. found that 52% of ovarian torsion cases in children occurred at the age group 9-14 years [2]. Misdiagnosis was found to be more common in premenarchal girls compared to women who were postmenarchal [3]. We describe a 10-year-old girl who presented with a recurrence of left ovarian torsion. The diagnosis, investigation and management of this case are discussed with reference to existing literature review.

Case Report

A 10-year-old girl presented with a two-day history of intermittent left sided abdominal pain, which worsened on the day of admission. She had

no fever, vomiting or change in bowel habit. There were no urinary symptoms or per vaginal bleed. She had a similar episode of abdominal pain with vomiting 1 month ago, where she had been diagnosed left ovarian torsion and had undergone left ovary detorsion. Examination during this current presentation revealed left iliac fossa localised tenderness but no palpable masses. Her pubertal staging was Tanner stage 2. Pelvic ultrasound (US) showed radiological findings of left ovarian torsion (Figure 1A, 1B and 2A). No definite mass or cyst was seen in the left ovary. Serum beta human chorionic gonadotropin (beta-hCG), cancer antigen 125 (CA-125), carcinoembryonic antigen (CEA) and alpha-fetoprotein (AFP) were not raised. Her unstimulated follicular stimulating hormone (FSH) of 0.8IU/L, luteinising hormone (LH) of 0.09IU/L and serum estradiol of < 37pmol/L were within prepubertal ranges. The patient underwent successful ovarian salvage with laparoscopic left ovary detorsion 5 hours after presentation. Intraoperative findings revealed a grossly enlarged left ovary which was tort with congestion of left fallopian tube. The right ovary also appeared enlarged but was not torsed. Both ovaries were viable. Bilateral oophorectomy was also done with fixation of both ovaries to the

*Correspondence to: Yee Lin Lee, Department of Paediatrics, Universiti Putra Malaysia, 43400, Serdang, Selangor, Malaysia; E-mail: yeelin@upm.edu.my

uterosacral ligament. Intraoperative incisional biopsy of bilateral ovaries showed no evidence of malignancy. A follow up ultrasound 5 months post operatively showed a reduction in size of both ovaries (left 8.51cm³ and right 9.01cm³). 11month post operatively, the ovaries had further reduced in size (left 5.7cm³ and right 8.3cm³).

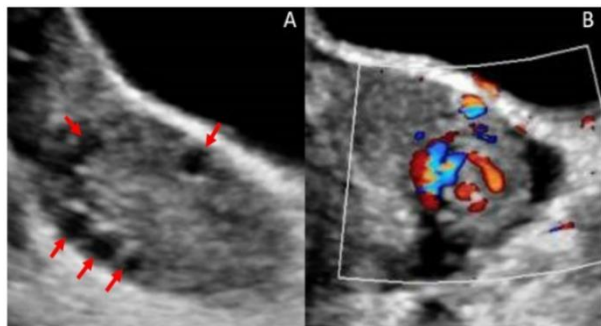

Figure 1: (A) US findings showing enlarged left ovary 18.51cm³ (normal reference size 2.2cm³ ±0.7 for 10 years old) with peripheral displacement of follicles (red arrows) and mildly echogenic central stroma [18].

(B) US doppler showing twisted vascular pedicle (whirlpool sign) adjacent to the enlarged left ovary.

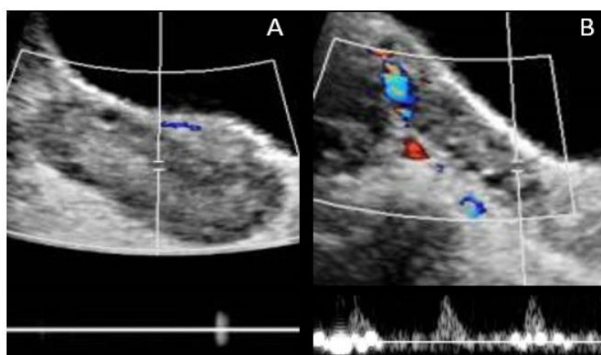

Figure 2: (A) US Doppler showing reduced venous wave form in left ovary.

(B) The right ovary was also enlarged measuring 13.63cm³ but had preserved arterial and venous blood flow.

Discussion

Premenarchal girls reportedly have a higher incidence of ovarian torsion in the absence of ovarian pathology [2-5]. Although the exact mechanism is not known, it could be postulated to be due to elongated infundibulopelvic ligaments or increased hormonal activity in this age group [6, 7]. This could explain the recurrence of ovarian torsion as seen in our patient. Early recognition and surgery are paramount to prevent ovarian necrosis. The presentation of acute onset unilateral abdominal pain should alert the clinician of this diagnosis, especially if similar episodes had occurred in the past. The most useful diagnostic radiological tool is a pelvic ultrasonography. Enlargement of the ovary with peripheral displacement of follicles is a feature of ovarian torsion due to odema from venous and arterial engorgement. A normal ultrasound however only has a sensitivity rate of 51% and cannot rule out ovarian torsion [2]. Doppler US demonstrates an absence of blood flow in the ovaries due to a compromised venous and arterial circulation in ovarian torsion but can be normal in 60% of cases due to dual blood

supply to the ovaries [8, 9]. The role of laparoscopy for diagnosis of ovarian torsion is more reliable compared to clinical and radiological evaluation. In this case, the ultrasound findings of left ovarian torsion were confirmed intraoperatively. The cause of right ovarian enlargement which was shown from pelvic US as well as visualized intraoperatively cannot be ascertained. There is a possibility of a concurrent right ovarian torsion which had spontaneously untwisted before the surgical procedure.

Laparoscopy is currently a more popular approach for surgical intervention for ovarian torsion compared to open laparotomy. Laparoscopy has a more favorable outcome in terms of lower morbidity rate and shorter hospital stay [10]. Laparoscopic detorsion is safe and preserves fertility in girls with torsion of normal ovaries [6, 11]. The majority of ovarian torsion occurs in patients with ovarian masses of 5cm or larger [2, 4, 12, 13]. Benign tumours are more common than malignancy as a cause of ovarian torsion [5, 13, 14]. A retrospective review combined with literature review by Oltmann et al reported that malignancy only constituted about 1.8% of twisted ovaries in 707 children [14]. In our patient, the clinical absence of precocious puberty and abdominal mass was not suggestive of an underlying ovarian pathology eg cyst or tumour. Furthermore, low levels of serum estradiol and tumour markers alleviated the suspicion of ovarian malignancy. This was later on confirmed by a normal intraoperative ovarian biopsy result. This patient would however require close ovarian surveillance post detorsion to ensure resolution of the enlarged ovaries. Persistence of ovarian masses may require reoperation. Patients with torsion of normal ovaries who had been treated conservatively by detorsion are at risk of recurrent torsion at the ipsilateral or contralateral side as was seen in this case [15]. Oophorectomy prevents the recurrence of ovarian torsion but remains controversial as the procedure carries a risk of reduced fertility due to interruption of fallopian tube function and blood supply [16, 17].

Conclusion

The occurrence of ovarian torsion in normal ovaries amongst premenarchal girls is a clinical entity that should be recognized by clinicians. Patients with ovarian torsion commonly presents with abdominal pain, in which the symptoms are indistinguishable from other surgical causes of acute abdomen. A history of similar presentation in the past alludes to the diagnosis of this condition. Diagnosis can be made from pelvic US, but laparoscopy is a more reliable diagnostic tool and preferred approach for surgical intervention. The surgical option of oophorectomy is individualized and should be considered in patients with recurrent torsion.

Conflicts of Interest

None.

REFERENCES

1. Piper HG, Oltmann SC, Xu L, Adusumilli S, Fischer AC (2012) Ovarian torsion diagnosis of inclusion mandates earlier intervention. *J Pediatr Surg* 47: 2071-2076. [[Crossref](#)]

2. Oltmann SC, Fischer A, Barber R, Huang R, Hicks B et al. (2009) Cannot exclude torsion — a 15-year review. *J Pediatr Surg* 44: 1212-1216. [[Crossref](#)]
3. Chang YJ, Yan DC, Kong MS, Wu CT, Chao HC et al. (2008) Adnexal torsion in children. *Pediatr Emerg Care* 24: 534-537.
4. Ci Huang, Mun-Kun Honga, Dah-Ching Dinga (2017). A review of ovary torsion. *Ci Ji Yi Xue Za Zhi* 29: 143-147. [[Crossref](#)]
5. Tsafir Z, Azem F, Hasson J, Solomon E, Almog B et al. (2012) Risk factors, symptoms, and treatment of ovarian torsion in children: The twelve-year experience of one center. *J Minim Invasive Gynecol* 19: 29-33. [[Crossref](#)]
6. Cass DL (2005) Ovarian torsion. *Semin Pediatr Surg* 14: 86-92. [[Crossref](#)]
7. Nur Azurah AG, Wan Zainol Z, Zainuddin AA, Lim PS, Sulaiman AS et al. (2015) Update on the management of ovarian torsion in children and adolescents. *World J Pediatr* 11: 35-40. [[Crossref](#)]
8. Sasaki KJ, Miller CE (2014) Adnexal torsion: review of the literature. *J Minim Invasive Gynecol* 21: 196-202. [[Crossref](#)]
9. Servaes S, Zurakowski D, Laufer MR, Feins N, Chow JS (2007) Sonographic findings of ovarian torsion in children. *Pediatr Radiol* 37: 446-451. [[Crossref](#)]
10. Cohen SB, Wattiez A, Seidman DS, Goldenberg M, Admon D et al. (2003) Laparoscopy versus laparotomy for detorsion and sparing of twisted ischemic adnexa. *JSLS* 7: 295-299. [[Crossref](#)]
11. Aziz D, Davis V, Allen L, Langer JC (2004) Ovarian torsion in children: is oophorectomy necessary? *J Pediatr Surg* 39: 750-753. [[Crossref](#)]
12. Varras M, Tsikini A, Polyzos D, Samara CH, Hadjopoulos G et al. (2004) Uterine adnexal torsion: Pathologic and gray-scale ultrasonographic findings. *Clin Exp Obstet Gynecol* 31: 34-38. [[Crossref](#)]
13. White M, Stella J (2005) Ovarian torsion: 10-year perspective. *Emerg Med Australas* 17: 231-237. [[Crossref](#)]
14. Oltmann SC, Fischer A, Barber R, Huang R, Hicks B et al. (2010) Pediatric ovarian malignancy presenting as ovarian torsion: incidence and relevance. *J Pediatr Surg* 45: 135-139. [[Crossref](#)]
15. Pansky M, Smorgick N, Herman A, Schneider D, Halperin R (2007) Torsion of normal adnexa in postmenarchal women and risk of recurrence. *Obstet Gynecol* 109: 355-359. [[Crossref](#)]
16. Spinelli C, Buti I, Pucci V, Liserre J, Alberti E et al. (2013) Adnexal torsion in children and adolescents: new trends to conservative surgical approach -- our experience and review of literature. *Gynecol Endocrinol* 29: 54-58. [[Crossref](#)]
17. Celik A, Ergün O, Aldemir H, Ozcan C, Ozok G et al. (2005) Long-term results of conservative management of adnexal torsion in children. *J Pediatr Surg* 40: 704-708. [[Crossref](#)]
18. Laurent Garel, Josee Dubois, Andree Grignon, Denis Filiatrault, Guy Van Vliet (2001) US of the Paediatric Female Pelvis: A Clinical Perspective. *Radiographics* 21: 1393-1407. [[Crossref](#)]